
Systemic treatment of acne

LEGEMIDLER I PRAKSIS

SONALI RATHOUR HANSEN

Email: rasoao@sus.no

CARSTEN SAUER MIKKELSEN

SUSANNE KROON

Stavanger University Hospital
Post box 8100
4068 Stavanger

Systemic treatment, usually with tetracyclines, often in combination with local treatment, is necessary in moderate to severe acne. If this has no effect, especially with severe and scar-forming acne, the patient should be referred to a dermatologist for assessment of treatment with isotretinoin.

Acne vulgaris is a disease of the sebaceous glands caused by the micro-organism *Propionibacterium acnes*, hyperplasia of the sebaceous glands and overproduction of sebum (1). It affects 80 – 85 % of teenagers and usually disappears before the age of 25 years. The most severe cases are seen in boys aged 17 – 19 years. There is a connection between the degree of severity of the acne and poor self-image, anxiety and depression, leading in turn to absence from school and place of work. Successful treatment leads to a pronounced improvement in mental health (2).

This article deals with the treatment of moderate to severe acne vulgaris with special emphasis on systemic drugs.

Material and method

The article is based on a non-systematic literature search in PubMed. The articles were selected on the basis of the authors' experience in the field.

Clinical findings

Moderate acne is characterised by a large number of inflammatory pustules. In more severe disease the patient has deep pustules, nodules, pseudocysts and cysts.

Acne conglobata is characterised by nodulocystic acne with communicating cysts and thick pus. Painful abscesses and pronounced scar formation may develop. In acne fulminans the patient develops ulcerations and necrotic acne with fever, reduced general condition, joint pain and leukocytosis.

Treatment principles

Combination treatment, where several aspects of the pathogenesis are attacked, is important for a successful result. Moderate and severe forms of acne are treated using systemic antibiotics, for example tetracyclines, often in combination with local keratolytic/antibacterial agents such as adapalene, benzoyl peroxide, clindamycin, or azelaic acid (Tab. 1). Patients who do not respond to treatment and/or develop scars or have psychosocial symptoms caused by acne should be evaluated with a view to systemic treatment with isotretinoin (3, 4).

Table 1

Treatment alternatives in moderate to severe acne

	Papulopustular rash	Nodular lesions. Acne conglobata
First choice treatment	Systemic antibiotic combined with local retinoid treatment, possibly with supplementary benzoyl peroxide or azelaic acid.	High dose systemic antibiotic combined with local retinoid treatment and/or benzoyl peroxide
Other choice of treatment	Systemic isotretinoin	Systemic isotretinoin. In acne fulminans also prednisolon
Alternative for women	Systemic antiandrogens combined with local treatment with retinoid, azelaic acid and/or benzoyl peroxide	Systemic antiandrogens combined with local treatment with retinoid, clindamycin and/or benzoyl peroxide
Maintenance treatment	Local treatment with retinoid possibly combined with benzoyl peroxide	Local treatment with retinoid, possible combined with benzoyl peroxide

In acne conglobata it may be advisable to use intra-lesion cortisone treatment of selected lesions. In acne fulminans, systemic treatment with cortisone is necessary. Local retinoids, for example adapalene, can be used as maintenance

therapy to prevent a flare-up after discontinuing systemic treatment (5).

Antibiotics

Tetracyclines inhibit bacterial protein synthesis by becoming incorporated in the secretion of the sebaceous glands; they inhibit bacterial lipases and prevent the breakdown of lipids to fatty acids, which trigger inflammation (Fig. 1). According to recent guidelines, systemic antibiotic treatment combined with local treatment is the first choice in moderate and severe acne.

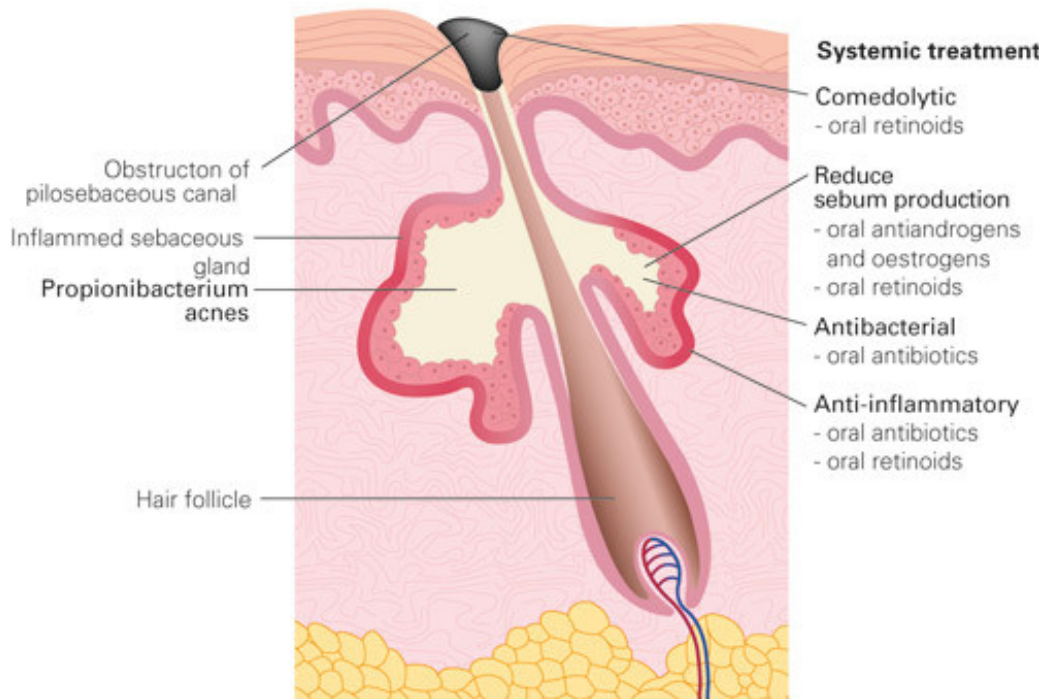

Figure 1 Anatomy of sebaceous gland and points of attack of various medicinal products

First generation tetracyclines such as tetracycline HCl and oxytetracycline are given in doses of 1 g daily divided into 2 doses. Second generation tetracyclines such as lymecycline 300 mg, doxycycline and minocycline 100 mg, are only given once daily. Minocycline is not registered in Norway. In more pronounced and widespread moderate acne, where low-dose tetracycline has not given a sufficient effect, higher doses of the drug should be used.

Second generation tetracyclines have a better pharmacokinetic profile and their absorption is not affected by intake of food and milk. A maximum treatment period of 3 – 4 months is recommended (5, 6), as the effect reaches a plateau after three months. Tetracycline should be combined with local treatment with retinoids and/or benzoyl peroxide, but not clindamycin solution, as this only gives a small additional benefit and increases the risk of development of resistance. There is no clinically relevant interaction between contraceptive pills and tetracyclines. Tetracycline should not be used concomitantly with systemic isotretinoin because of the risk of rise in intracranial pressure.

Erythromycin 500 mg twice daily may be tried as an alternative to tetracycline, although increased resistance to *P. acnes* has been described. Trimetoprim with or without sulphmetoxazole is not indicated in acne vulgaris, partly because of the risk of severe allergic reactions (6).

Isotretinoin

Isotretinoin, a vitamin A acid derivative, is effective in nodular, cystic and conglobate acne. Isotretinoin reduces sebum production and has keratolytic and antiinflammatory actions (Fig. 1). This treatment should only be started by a dermatologist or by a doctor who has good knowledge of the prescription regulations. The indication is severe acne that does not respond to systemic antibiotics in combination with local preparations. In nodulocystic, scar-forming and trunk acne, and in patients with pronounced psychosocial symptoms caused by the condition, this treatment should be considered earlier (4). The normal dose is 0.5 – 1 mg/kg/day, daily for four months, possibly longer. A cumulative dose of 120 – 150 mg/kg/course reduces the risk of recurrence. The effect of isotretinoin should not be evaluated until several months after completing treatment, as the improvement often continues after stopping treatment. The tablets are taken with food, because this gives the best absorption.

The most common side-effects of systemic isotretinoin are dry mucous membranes, nose bleed, and dry skin. Mental symptoms such as depression and mood changes have been reported, but it is not certain whether these are caused by the drug or by the skin disease. Several patients mention increased mental well-being after finishing treatment (7). Isotretinoin is teratogenic, so safe contraception is obligatory during the whole period of treatment and for a minimum of four weeks after stopping treatment.

Antiandrogen treatment

Contraceptive pills with cyproterone acetate ethinyl oestradiol and drospirenone ethinyl oestradiol have antiandrogenic properties, have an inhibitive effect on sebum production and can be used to treat acne in women (Fig. 1).

Spirolactone has previously been described as an effective drug in doses of 25 – 100 mg twice daily for a minimum of six months. In a new Cochrane overview, however, spironolactone has little effect in the treatment of acne (5). Antiandrogenic treatment is contraindicated in men.

Other treatment

In studies where a comparison is made between laser treatment, light therapy, and photodynamic treatment (PDT) of acne, the best effect of photodynamic treatment was found with inflammatory acne (5, 9). This gives reduced sebum production and inhibits the growth of P acnes. The treatment is painful. The optimal treatment procedure has not yet been clarified. There is no reason to recommend these methods at present.

Treatment of pregnant women

Systemic treatment with isotretinoin, contraceptive pills and tetracyclines is contraindicated during the whole pregnancy. From the second to the third trimester, systemic treatment with erythromycin can be used.

Acne scars

Acne scars may be hypertrophic or hypotrophic. Variations in inflammatory response and genetic predisposition seem to affect the development (10). Hypertrophic scars can be treated with intralesional corticosteroid injections, such as triamcinolone 10 – 40 mg several times. Hypotrophic acne scars should be treated during a quiescent phase, 12 – 24 months after stopping acne treatment. The alternatives are many, but not always good: dermabrasion, chemical peeling, surgical intervention, and laser treatment, including fractionated CO₂ laser and YAG laser (3). These forms of treatment are carried out by some dermatologists and plastic surgeons.

Post-inflammatory hyperpigmentation is seen, particularly in those with a dark skin type, and may be present for up to 18 months, but then diminishes spontaneously.

Conclusion

Moderate and severe acne should primarily be treated with systemic antibiotics, such as tetracyclines, preferably in combination with local keratolytic and/or antibacterial agents. Patients with scar-forming or severe acne and those who experience a lack of effect with other treatment should be referred to a dermatologist with a view to systemic treatment with isotretinoin.

Interest conflicts:

None

Tabell

Key points
<ul style="list-style-type: none">• Moderate and severe acne should be treated with systemic tetracyclines in combination with local agents such as adapalene and benzoyl peroxide• Patients with severe and scar-forming acne that does not respond to systemic antibiotic treatment should be treated with isotretinoin.

LITERATURE

1. Mikkelsen CS, Hansen SR, Kroon S. Lokalbehandling av akne. (Local treatment of acne). *Tidsskr Nor Legeforen* 2010; 130: 33–4.
2. Kaymak Y, Taner E, Taner Y. Comparison of depression, anxiety and life quality in acne vulgaris patients who were treated with either isotretinoin or topical agents. *Int J Dermatol* 2009; 48: 41 – 6. [PubMed] [CrossRef]
3. Gollnick H, Cunliffe W, Berson D et al; Global Alliance to Improve Outcomes in Acne. Management of acne: a report from a Global Alliance to Improve Outcomes in Acne. *J Am Acad Dermatol* 2003; 49 (suppl): pps 1 – 37. [PubMed]
4. Layton AM, Dreno B, Gollnick HP et al. A review of the European Directive for prescribing systemic isotretinoin for acne vulgaris. *J Eur Acad Dermatol Venereol* 2006; 20: 773 – 6. [PubMed] [CrossRef]
5. Thiboutot D, Gollnick H, Bettoli V et al; Global Alliance to Improve Outcomes in Acne. New insights into the management of acne: an update from the Global Alliance to Improve Outcomes in Acne group. *J Am Acad Dermatol* 2009; 60 (suppl): pps 1 – 50. [PubMed] [CrossRef]
6. Dréno B, Bettoli V, Ochsendorf F et al; European Expert Group on Oral Antibiotics in Acne. European recommendations on the use of oral antibiotics for acne. *Eur J Dermatol* 2004; 14: 391 – 9. [PubMed]
7. Goodfield MJ, Cox NH, Bowser A et al. Advice on the safe introduction and continued use of isotretinoin in the U.K. 2010. *Br J Dermatol* 2010; 162: 1172 – 9. [CrossRef]
8. Brown J, Farquhar C, Lee O et al. Spironolactone versus placebo or in combination with steroids for hirsutism and/or acne. *Cochrane Database Syst Rev* 2009; nr. 2: CD000194. [PubMed]

9. Hædersdal M, Togsverd-Bo K, Wulf HC. Evidence-based review of lasers, light sources and photodynamic therapy in the treatment of acne vulgaris. *J Eur Acad Dermatol Venereol* 2008; 22: 267 – 78. [PubMed] [CrossRef]
 10. Holland DB, Jeremy AH, Roberts SG et al. Inflammation in acne scarring: a comparison of the responses in lesions from patients prone and not prone to scar. *Br J Dermatol* 2004; 150: 72 – 81. [PubMed] [CrossRef]
-

Publisert: 21 January 2011. *Tidsskr Nor Legeforen*. DOI: 10.4045/tidsskr.10.0569

Received 13.5 2010, first revision submitted 18.9. 2010, approved 14.10. 2010. Medical Editor
Petter Gjersvik

© Tidsskrift for Den norske legeforening 2026. Downloaded from tidsskriftet.no 25 June 2026.